

WALKING POSTER PRESENTATION

Open Access

Evaluation of a free-breathing myocardial T_1 mapping using magnetization-prepared slice interleaved spoiled gradient echo imaging in patient

Jihye Jang^{1,2*}, Sébastien Roujol¹, Tamer A Basha¹, Shingo Kato¹, Sophie Berg¹, Warren J Manning^{1,3}, Reza Nezafat¹

From 18th Annual SCMR Scientific Sessions
Nice, France. 4-7 February 2015

Background

Quantitative myocardial T_1 mapping shows promise for assessment of various cardiomyopathies. Most available sequences are generally acquired within a breath-hold using a balanced SSFP (bSSFP) imaging readout. However, the signal obtained from a bSSFP imaging readout is T_2 dependent, sensitive to magnetization transfer and has increased susceptibility to the B_0 field inhomogeneity leading to regional variations in T_1 estimates (1). Recently, we developed a novel T_1 mapping sequence for free-breathing, multi-slice, myocardial T_1 mapping using a slice-interleaved T_1 sequence with spoiled gradient echo (GRE) imaging readout. However, the feasibility of this sequence in patient has not yet been studied. In this study, we sought to demonstrate the feasibility of this sequence in patients and its ability to detect abnormal T_1 times.

Methods

Sixteen patients referred to clinical CMR for assessment of cardiomyopathy (54 ± 21 y, 13 m) and eleven control healthy adult subjects (35 ± 21 y, 4 m) were recruited for this study. Subjects were scanned on a 1.5 T Philips scanner. Native T_1 mapping was performed using a free-breathing slice interleaved acquisition which enables simultaneous acquisition of 5 slices using multiple inversion recovery (IR) experiments (2). All the 5 slices are acquired once in each IR experiment, which enables the sampling of the undisturbed T_1 recovery curve. Each T_1 -weighted image was acquired using an ECG-triggered acquisition with a GRE imaging readout ($TR/TE/\alpha=4.3/$

$2.1\text{ms}/10^\circ$, $FOV=280 \times 272$ mm², voxel size= 2×2 mm², slice thickness=8 mm, 5 slices, number of phase-encoding lines=43, linear ordering, 10 linear ramp-up pulses, SENSE factor=2.5, half Fourier=0.75, bandwidth=382Hz/pixel). Prospective slice tracking was combined with retrospective image registration to correct for respiratory motion. Myocardial native T_1 values were evaluated using a 16 myocardial segment model for all healthy subjects and patients.

Results

Native T_1 times in the healthy subject control group were 1094 ± 24 ms. Figure 1 shows an example of native T_1 maps obtained in three patients where native T_1 times (1114ms, 1086ms, and 1111ms) were in the same range as in the healthy subject control group. Homogeneous and consistent T_1 times were obtained over the whole myocardium in these patients and the visual quality of T_1 map was excellent. Figure 2 shows an example of native T_1 maps obtained in two patients where elevated T_1 times can be observed (1197ms and 1158ms). Elevated T_1 times were consistent across multiple myocardial segments.

Conclusions

Free-breathing myocardial T_1 mapping using magnetization-prepared slice interleaved spoiled gradient echo imaging is feasible in patients and provides excellent T_1 map quality which enables the detection of altered native T_1 times in the presence of specific cardiomyopathies.

¹Department of Medicine, Beth Israel Deaconess Medical Center and Harvard Medical School, Boston, MA, USA

Full list of author information is available at the end of the article

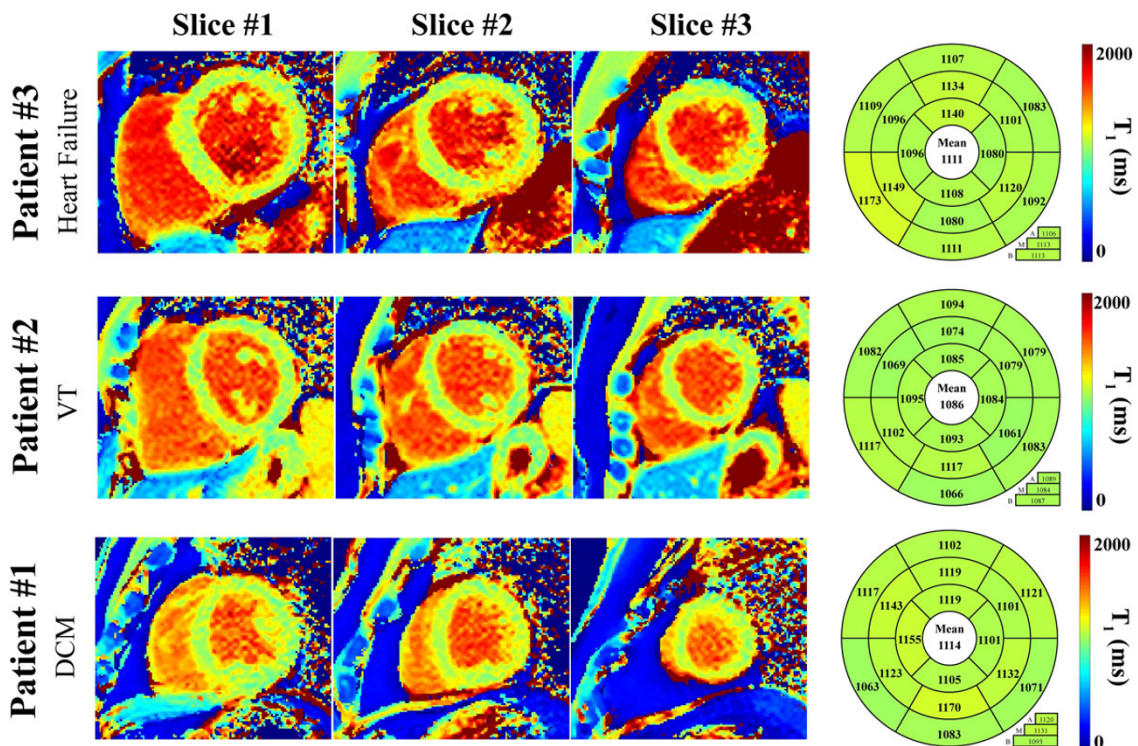

Figure 1 Example of native T_1 maps obtained in three patients using the proposed sequence. Each map was evaluated using a 16 myocardial segment model using the three mid-ventricular slices. These patients were referred to CMR with the following indications: Patient #1-dilated cardiomyopathy (DCM), patient #2-ventricular tachycardia (VT) and patient #3-heart failure. Homogeneous and consistent T_1 times were obtained over all myocardial segments. Native T_1 times obtained in these patients was similar to the average native T_1 time of the healthy subject control group (1094 ± 24 ms).

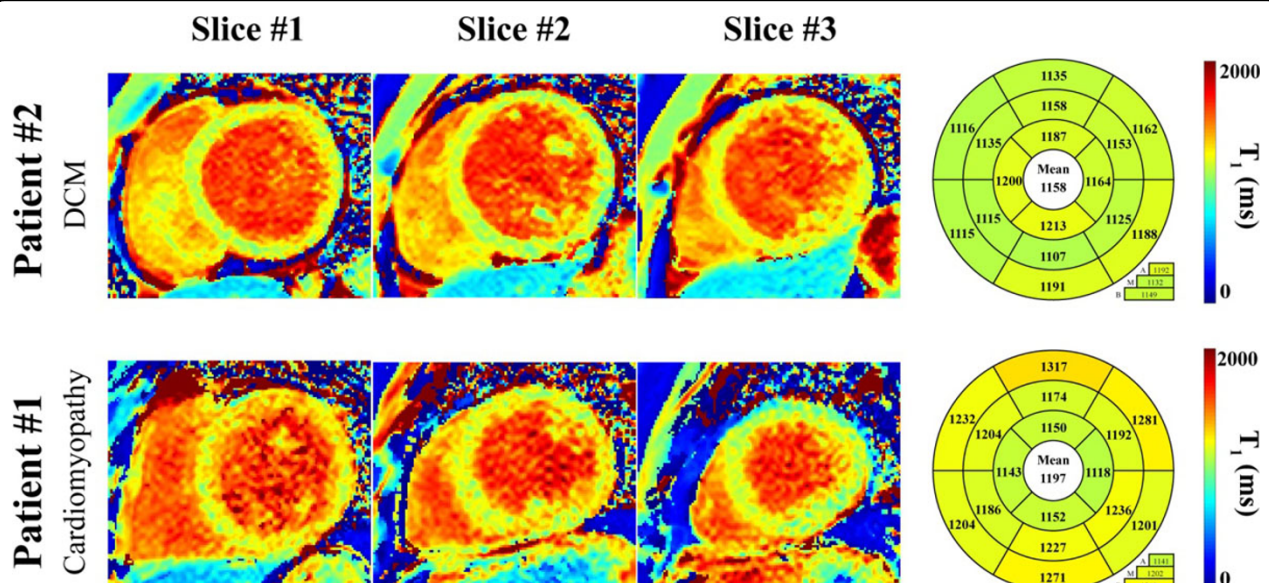

Figure 2 Example of native T_1 maps obtained in two patients using the proposed sequence. Each map was quantified using a 16 myocardial segment model using the three mid-ventricular slices. These patients were referred to CMR with the following indications: Patient #1-assessment of cardiomyopathy and patient #2-dilated cardiomyopathy (DCM). Elevated native T_1 times were observed in these patients when compared to the healthy subject control group (1094 ± 24 ms).

Authors' details

¹Department of Medicine, Beth Israel Deaconess Medical Center and Harvard Medical School, Boston, MA, USA. ²Computer Aided Medical Procedures, Technische Universität München, Munich, Germany. ³Department of Radiology, Beth Israel Deaconess Medical Center and Harvard Medical School, Boston, MA, USA.

Published: 3 February 2015

References

1. Kellman : *JCMR* 2013.
2. Weingärtner : *MRM* 2014.

doi:10.1186/1532-429X-17-S1-Q130

Cite this article as: Jang et al.: Evaluation of a free-breathing myocardial T₁ mapping using magnetization-prepared slice interleaved spoiled gradient echo imaging in patient. *Journal of Cardiovascular Magnetic Resonance* 2015 **17**(Suppl 1):Q130.

**Submit your next manuscript to BioMed Central
and take full advantage of:**

- Convenient online submission
- Thorough peer review
- No space constraints or color figure charges
- Immediate publication on acceptance
- Inclusion in PubMed, CAS, Scopus and Google Scholar
- Research which is freely available for redistribution

Submit your manuscript at
www.biomedcentral.com/submit

